# FIELD STUDIES ON PARASITIC DISEASES CAUSED BY ENCYSTED METACERCARIAE AMONG SOME WILD AND CULTURED FRESHWATER FISHES

Eissa, I. A. M.; Badran, A. F.; Mona Abd El-Wahab\* and Walaa El-Shaer\*

Dept.of Fish Diseases and Management. Fac .of Vct. Med. Suez Canal Univ.

\*Animal Health Research Institute, Ismailia branch.

### ABSTRACT

A total number of 275 freshwater fish (100 of Clarias gariepinus, 100 of wild Oreochromis niloticus and 75 of cultured O. niloticus) were randomly collected alive from
Nile branches and a private fish farm in Ismailia governorate. The fishes were investigated for encysted metacercariae. There were no pathognomonic clinical signs or abnormalities on the external body surface. The isolated encysted metacercariae are identified as Cynodiplostomatid, Heterophid, Prohemistomatid, Euclinostomum.and
Clinostomum metacercariae. The results revealed total prevalence of 50, 47 and 13.3%
in C. gariepinus, wild O.niloticus and cultured O.niloticus respectively. Such metecercariae prevailed in spring in wild O.niloticus and C.gariepinus while cultured
O.niloticus prevailed in summer. The site specificity showed high prevalence in musculature of C. gariepinus, in kidney of wild o.niloticus and in spleen of cultured
O.niloticus. In addition, it is revealed that the prevalence in both males and females are
nearly equal in C. gariepinus and cultured o.niloticus while females of wild o.niloticus
we highly prevailed than males.

الملخص العربى دراسات حقلية عن الأمراض الطفيلية الناتجة عن الإصابة باليرقات المتحوصلة في بعض أسماك المباه العذبة الحرة والمستزرعة

إسماعيل عبدالمنعم عيسى أحمد فكرى حسين بدران منى عبدالوهاب شريفه ولاء الشاعاء

قسم أمراض الأسماك ورعايتها ، كلية الطب البيطرى، جامعة ثناة المدوس معمل بحوث صحة الحيوان بالإسماعيلية\* Elssa, I. A. M.; et al... 30

شملت الدراسة ١٠٠ من الأسماك القطبة و١٠٠ من البلطى النيلى الحر التى تم تجميعها من نهر النيل بالإضافة إلى ٧٥ من البلطى النيلى الحر التى تم تجميعها من نهر النيل بالإضافة إلى ٧٥ من البلطى النيلى المستزرع من مزرعة مسكية خاصة بمعافظة الإسماعيلية، ويقعصها لم تلاحظ أى من العلامات المرضية المسيرة في الأسماك المساية، وقد نين من الصفة التشريعية وجود يرقات متحوصلة في الأعضاء الداخلية وتم التعرف عليها بوهيموستوماتيد، هنهووفيد، مينودبلوستوماتيد،

وقد تم تسجيل نسب الإصابة بالبرقات المتحوصلة على النحو التالى ٥٠، ٤٧، ٣، ٢٠٪ في القرموط الإفريقي والبلطى النيلي الحر والمستزرع على الثوالي، وقد تبين أن نسب الإصابة تزيد في القرموط الإفريقي والبلطى النيلي الحرفي فصل الربيع بينما تسود في البلطى النبلي المستزرع في قصل الصيف.

أما أماكن التواجد فكانت العضلات في القرموط الإفريقي والكلى في البلطى النبلي الحر والطحال في البلطى التيلي المستزرع كما سجلت إناث أسماك البلطى النبلي الحر النسبة الأعلى في الإصابة بينما تساوت نسب الإصابة في ذكور وإناث القرموط الإفريقي والبلطى النبلي المستزرع.

### INTRODUCTION

The presence of encysted or excysted metacercariae are very common especially in freshwater fishes as that may cause public health importance when infested fish eaten with insufficient cooking or light salting (Eissa, 2002).

Also, it leads to great economic losses via decreasing body gain as well as they lead to fish immeraketable for human consumption (Eissa, 2002, Ployd, 2003; and Samaha, 2004).

Different data dealing with such infections in various areas and fishes were recorded (Shaspan 1997, Maather El-Amie, 2001, Salah et al., 2005 and Sawsan Elsheshnagui et al., 2006).

The present study was planned to investigate the problems in some cultured and wild freshwater fishes (Clarias gariepinus and Oreochromis niloticus) associated with the most prevailing encysted metacercariae regarding season, sex and site specificity in such fishes.

Mansoura, Vet. Med. J.

### **MATERIAL AND METHODS**

#### Figh:

A total number of 275 of freshwater fishes of different body weights were represented as 100 Clarias gariepinus, 100 wild Oreochromis niloticus and 75 eultured O. niloticus were collected randomly in different seasons. The collected fishes were transported alive to the Fish Diseases Laboratory, Faculty of Veterinary Medicine, Suez Canal University.

### Clinical picture and gross examination

The clinical examination of examined fishes was performed according to the methods adopted by Conroy and Hermann (1981) for detecting abnormalities or presence of any cysts externally. The abdominal wall of examined fish was removed; the internal organs and musculature were exposed and examined macroscopically for any gross abnormalities.

## Parasitological examination

### A · Microscopical examination:

The microscopical examination was carried out using the compression technique according to Morishita et al. (1965) for the detec-

tion of encysted metacercariae (EMC) which may lodged in/or attached on different organs and tissues of the examined fishes.

# B- Fixation, staining and mounting of the EMC:

The procedures were done according to the techniques described by Kruse and Pitchard, (1982). It was carried out by keeping the EMC between two slides. By gentle pressure, they were fixed in small vials containing (10%) formalin or AFA (alcohol formaline acette acid). left overnight then washed with tap water to get rid traces of formalin solution and stained with alum carmine stain (Lucky, 1977) and Semiction's acetocarmine stain (Kruse and Pitchard, 1982). They were dehydrated using assending grades of ethyl alcohol which were changed several times to insure dehydration and eleared in clove oil. The specimens were mounted in Canada balsam and left to dry in a hot air oven at suitable temperature (40°C) and covered with a cover slide. Identification of the revealed EMC is carried out according to Yamagoti (1958).

### RESULTS

### Clinical Examination:

There were no pathognomonic clinical signs or abnormalities on the external body surface of the examined fishes except slight curvature anomaly and abdominal buiging in wild Ontiloticus.

### Postmortem examination:

in some cases of O. niloticus and most cases of C. gartepinus, there were white or whitish cysts like nodules varying in size from pin head to pea size were found on gills, heart,

liver, spiech, kidneys, intestinal wall, ovary, testis, brain and musculature (Fig. 1,2).

## Parasitological Examination:

The isolated EMC were differentiated into spherical or subspherical in shape, double walled cyst. The outer wall was fragile and easily ruptured but the inner one was difficult to remove without injuring the EMC. The whole cyst measured 0.24-0.29 (mean 0.26 mm) length, 0.17-0.23 (mean 0.20 mm) width. They had well developed suckers. The oral sucker was subterminal. It was identified as Prohemistomatid (plate 1. A). Another EMC was spherical encircled by two thin layers. The ventral sucker was larger than oral one. The characteristic features were fine streaks of black coloration (melanin pigment) in the infested musculature. It was identified as Heterophid (plate 1, B). Also, EMC revealed cyst wall has two layers where the outer one was thick and the inner was thin and hyaline. Oral and ventral suckers were well developed and nearly equal in size. Intestinal caeca extended nearly to posterior extremity, gonads are easily seen in posterior fourth of the metacerearial body together with the exerctory vesicle and excretory pore. It was identified as Cyanodiplostomatid (plate 1.C). Large metacercariae were grayish white peas in the tissue of the kidneys. It was leaf shaped and fairly large. It measured 5 to 16 mm in length and 1.5 to 5 mm in width. The ventral sucker was very large (about 5 times of the oral sucker) with a short esophagus has thick muscular bulb like. The intestinal caeca were largely swollen in their anterior parts. In further course they were narrow and very irregular in outline (12 and 15 long branches) with dark pigmentation. The two testes were situated in

the posterior third of the body and the ovary was round, small and located between the testes. It was identified as Euclinostomatid (plate I.D). Another EMC characterized by yellow to orange color, spherical in shape with the cyst wall very thick. It was elongated and large measuring 02.0-02.20 (mean 02.10 mm) in length and 0.32-0.52 (mean 0.42 mm) in width. The suckers were well developed. The oral sucker present subterminally and the ventral sucker was large, spherical in shape. Ceaea were very long and extended to the posterior end. The genitalia were III developed. It was identified as Clinostomatid (plate 1.E).

Total and seasonal prevalence: The highest prevalence was found in C. garlepinus (50%), followed by wild Oreochromis niloticus (47%), then cultured O.niloticus (13.30%). Also, the results revealed that EMC prevailed in spring in wild O.niloticus and C.gariepinus while in cultured Omiloticus prevailed in summer, Table, 1. The site specificity showed high prevalence in musculature (C. garlepinus) in kidneys (wild o.niloticus) and in spleen (cultured O.nilotieus), Table, 2. in addition, it is revealed that the prevalence in both males and females are nearly equal in C. gariepinus and cultured oiniloticus while females of wild o.niloticus were highly prevailed than males. Table, 3.

# DISCUSSION

The current study revealed that in fish metacreariosis, there are no characteristic clinical signs or abnormalities on the external body surface. These results support the findings of **Eisss** (2002) who recorded that there

no pathognomonic signs in the internal parasitic diseases. The postmortem findings were manifested as emaciation, paleness or hemorrhagic. In some cases, there were enlargement of liver, gall bladder, spieen, and kidneys. In some cases of O.niloticus and most eases of C.garlepinus there were white or whitish cysts like nodules varying in size from pin head to pea size varying in locations, on most of the internal organs and musculature. These findings are nearly similar to the results given by Woo (1995), Rawia Adway (2000), Eissa et al. (2001), Bassiony (2002) and Osman (2001).

Based on the morphological and parasitological examinations, the isolated encysted metacercariae from the examined fishes are identified as Cynodiplostomatid, Heterophid, Prohemistomatid, Euclinostomum, and Clinostomum. These results agreed with the descriptions given by Yamagute (1958), Eissa et al. (1996), Shappan (1997), Maather El Lamie (2001) and Noor El-Deen (2008).

In the present investigation, the highest total prevalence was found in C. garlepinus followed by wild and cultured O. niloticus as 50. 47 and 13.3% respectively. These nearly agreed with Amany Abbase (1997) and Masther El Lamie (2001). These findings may be attributed to that both C. garlepinus and wild O. niloticus live in a media rich in aquatic snails in nature where such snails nearly rare in O. niloticus cultured in fish farms.

Regarding the seasonal variation, it is revealed that EMC prevailed in spring in wild Omlloticus and Carriepinus while cultured Omiloticus prevailed in summer and the lowest in winter. These results nearly agreed with Shaapan (1997) and Tagreed Ibrahim (2000) who found that the highest prevalence was in summer and the lowest in winter. These findings may be attributed to the water temperature which plays an important role in prevalence. The site specificity showed high prevalence in musculature (C. gariepinus), in kidney (wild o.niloticus) and in spleen (cultured O.niloticus). These results among C.garlepinus agreed with Olfat Mahdy (1991): Tagreed Ibrahlm (2000) and Masther El Lamie (2001) who found that the highest prevalence in C.garlepinus was in musculature. However, our results disagreed with those given to O. niloticus by Olfat

Mahdy (1991); who found that the highest prevalence was in musculature. Taghreed Ibrahim (2000) and Maather El Lamie (2001) who found that the highest prevalence was in gills.

Concerning the prevalence in relation to sex, only females were highly infected than males in wild O.niloticus, while both sexes were equally prevailed in both cultured O.niloticus and C. gariepinus. This may be attributed to the spawning period of wild O. niloticus where they are slow, weak and easily exposed to cercarial attack. On the other side, these results disagreed with **Eissa and Hala** (1993) who found that the males were higher than females in case of yellow grub disease in tilaptas.

Table (1): Total and seasonal prevalence of EMC in the examined fishes.

C.	gariepi	nus	Wile	) O. nile	ticus	Cultured O.niloticus				
a	b	%	8	b	0/4	Ð	ь	%		
25	16	64.00	25	18	72.00	25	1	4.00		
25	11	44.00	25	14	56.00	25	8	32.00		
25	12	48.00	25	9	36.00	25	1	4.00		
25	11	44.00	25	6	24.00	_	-	-		
100	50	50.00	100	47	47.00	75	10	13.30		
	25 25 25 25 25	a b 25 16 25 11 25 12 25 11	25     16     64.00       25     11     44.00       25     12     48.00       25     11     44.00	a     b     %     a       25     16     64.00     25       25     11     44.00     25       25     12     48.00     25       25     11     44.00     25	a     b     %     a     b       25     16     64.00     25     18       25     11     44.00     25     14       25     12     48.00     25     9       25     11     44.00     25     6	a     b     %     a     b     %       25     16     64.00     25     18     72.00       25     11     44.00     25     14     56.00       25     12     48.00     25     9     36.00       25     11     44.00     25     6     24.00	a     b     %     a     b     %     a       25     16     64.00     25     18     72.00     25       25     11     44.00     25     14     56.00     25       25     12     48.00     25     9     36.00     25       25     11     44.00     25     6     24.00     -	a     b     %     a     b     %     a     b       25     16     64.00     25     18     72.00     25     1       25     11     44.00     25     14     56.00     25     8       25     12     48.00     25     9     36.00     25     1       25     11     44.00     25     6     24.00     -     -		

a: No. of examined fish

b: No. of infested fish

Table (2): Comparative prevalence of E.M.C. among different infested organs in infested fishes.

Organs	_	rlepinus & %	0. n	Vild iloticus & %	Cultured  O. niloticus  No. & %			
Musculature	44	(88.0)	17	(35.42)	1	(10.0)		
Liver	18	(36.0)	22	(45.83)	3	(30.0)		
Kidneys	9	(15.0)	28	(58.33)	3	(30.0)		
Heart	13	(26.0)	13	(27.80)		-		
Gills	5	(10.0)	20	(41.0)		_		
Spleen	5	(10.0)	25	(52.0)	6	(60.0)		
Testis	3	(06.0)		-		•		
Ovary	1	(02.0)	2	(04.10)		**		
Brain		_	15	(31.0)		₩		

Table (3): Prevalence of EMC in the examined fish in relation to sex.

	Clarios garlepinus						Wild O. nlloticus						Cultured O. niloticus					
	ð			Q		8		Q		ð			O <sub>+</sub>					
	¥	b	%	8	b	%	8	b	%	8	b	11/4	*	ь	%	8	b	%
Spring	20	12	60.00	5	4	80.00	16	01	62.50	9	8	88.77	11	1	09.10	14	-	-
Summer	16	7	43.75	9	4	44.44	16	7	43.75	9	7	77.77	20	5	25.00	5	3	40.00
Autumn	18	9	50.00	7	3	42.85	20	6	30.00	5	3	60.00	14	-	-	11	1	09,10
Winter	23	10	41.66	2	1	50.00	12	4	33.33	13	2	15.38	•		-		~	-
Total	77	38	49,35	23	12	52.17	64	27	42.18	36	20	55.55	45	6	13.00	30	4	13,33



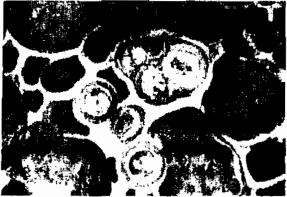

infested by large EMC in all musculature regions.

Figure (1): Showing Clarias garlepinus Figure (2): Showing Ovary of Oreochromis niloticus infested by Heterophyed metacercariae.

Eissa, I. A. M.; et al...

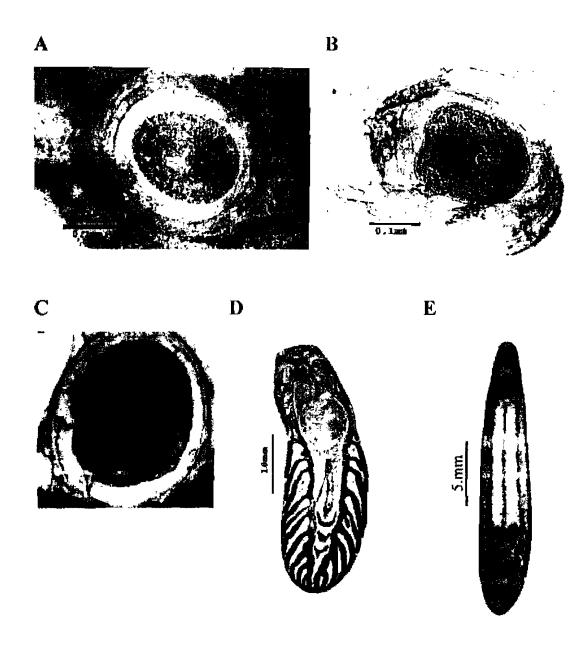

Plate (1) Showing metacercarea which isolated from C. garlepinus and O. niloticus

A. Prohemistomatid, B. Heterophid C. Cynodiplostomatid D. Euclinostomum

E. Clinostomatide metacercarea

### REFERENCES

Amany Abbass (1997): Role of fish as an intermediate host of some trematodes in birds. Ph.D. Thesis, Fac. of Vet. Med. (Moshtohor), Zagazig Univ., Egypt.

Bassiony, A. E. (2002): Studies on the prevailing internal parasitic diseases among some cultured freshwater fishes in Kafr El-Sheikh Province. M.V.SC., J. Fac. of Vet. Med. Tanta Univ.

Conroy. D. A. and Hermann. L. R. (1981): Textbook of fish diseases. T.F.II. Publ. West Sylvania.

**Eissa, I. A. M. (2002)**: Parasitic fish discases in Egypt. Dar El-Nahdda El-Arabia Publishing Cairo, Egypt. (2), P.(89).

Eissa, I. A. M. and Hala, M. F. (1993): Studies on yellow grub disease in Nile Bolti. Beni-Suef, Vct. Med. Res., III (1), 96-107.

Eissa, I. A. M.; Diad, A. S. and Badran, A. P. (1996): Studies on some internal parasitic diseases among wild and cultured O. niloticus fish. 7th Sci. Cong., Fac. of Vet. Med. Assult. 274-289.

Elesa, I. A. M.; Mona, M. A. Sherif; Hala, M. El-Genaidy and Aly, S. M. (2001): Yellow grub disease among Oreochromis niloticus in relation to food quality and pathological alterations. Suez Canal Vet.Med. Unt. J. IV (2).

Floyd, R. F. (2003): Introduction to fish health management. Department of fisheries

and aquatic sciences, Florida Cooperative extension service, Institute of food and agricultural sciences, University of Florida, circular 921.

Kruse, G. O. W. and Pritchard, M. H. (1982): The collection and preservation of antimal parasites. Univ. of Nebraska Press, United States of America.

Lucky, Z. (1977): Methods for the diagnosis of fish diseases. Amer. Int. Publishing Com. PVT Ltd., New York.

Maather Elamie, (2001): Studies on the diseases resulting from E.M.C. in some freshwater fishes. M. V. Sc. Thesis. (Fish Diseases and Mongement). Facu.of Vet. Medicine, Suez Canal University.

Morishita, K.; Komiya, Y. and Marsubayshi, H. (1965): Progress Medical Parasitology in Japan. Vol. II. Meguro Parasitological Museum. Tokyo.

Noor El- Deen, A. I. (2006): comparative studies on the prevailing parasitic diseases in monosex tilapia and natural male tilapias in kafr el-sheikh gov. fish farms. Ph. D. Thesis of Vet. Med. Sci. Kafr El-Sheikh Uni.

Offat Mahdy (1991): Morpho-blological studies on the role of some freshwater fishes in transmitting parasitic helminthes of some avian hosts. Ph.D. Thesis, Fac. of Vet. Med.. Cairo Univ.

Osman, A. H. (2001): Studies on parasitie gill affections in some cultured freshwater

fishes, M.V.Sc. Thesis, .Faculty of Vet. Medicine, Suez Canal University.

Rawia, Adawy (2000): Studies on the parasitic diseases of some freshwater fishes in Dakahila Gov. Ph. D. Degree of Vet. Sci. Fac. of Vet. Med. Cairo Univ.

Salah, Aly; Ismail, Eissa; Ahmed, Badran; Maather, Elamie and Boushra Hussein (2005): Pathological Studies on E.M.C. Infections among Some Freshwater Fish in Egyptian Aquaculture. Worldfish Centre, Fish Health, Egypt

Samaha, H. I.; Y. N., Haggag and Nadia Mahfous (2004): Brackish and marine water fish as a source of certain bacterial pathogens to human beings. The 4<sup>th</sup> Sci. Conference for Vet. Med. Researches Fac. Vet. Med. Alex. Univ. 2-4 October.

Sawsan Eisheshnagui, Nabila, F. E. Soliman and Takwa, H. Esmail (2006): Prevalence of fish-borne parasite in some fishes in Alexandria, with special reference to Antsakis simplex larva, 8th Sci. Vet. Med. Zag. Conference.

Shaapan, R. M. (1997): Parasites of fishes and its effect on public health. M.V.Sc. Thesis, Fac. of Vet. Med., Cairo Univ.

Soulsby, E. J. (1982): Helminths, Arthropodes and Protozoa of domesticated animals. 7<sup>th</sup> ed. The English book society and Beilliere. Tindall and London.

Taghreed, Ibrahim, (2000): Studies on metacercarial parasitic infestation in some freshwater fishes M.V.Sc. Thesis, Catro Uni., Egypt.

Woo, P. T. K. (1995): Fish diseases and disorders Vol. I (protozoan and metazon infections) CAB, Int., Wallingford, Oxan, UK.

Yamaguti, S. (1988): Systema Helminthum. Vol. I. Digenetic trematodes of vertebrates. Part I & tl. Interscience Publishers, Inc., New York & London.