

General Surgery Written Exam.

Dermatology

21TH October 2013

All questions must be answered Number of Questions :3 Time Allowed : 3 hours Total marks : 100

14,77 = 00 ly 16/1

- 1- What are causes and management of lower lip ulcers
- 2- Discuss clinical picture ,complications and management of lower limb varicose veins
- 3- Differential diagnosis of nipple discharge
- 4- Staging of malignant melanoma

Good Luck

امتحان الشفوى والاكلينيكي الثلاثاء 28 /10 الساعة الثامنة صباحا ان شاء الله

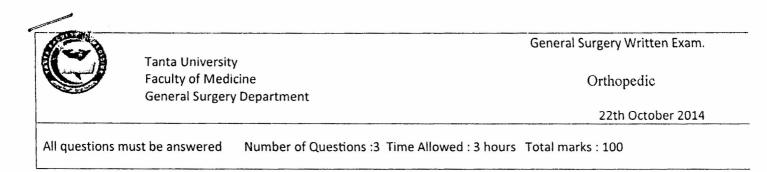

1- You are asked to review a 67-year-old man on the orthopaedic ward who underwent a total knee replacement 4 days ago. The nursing staff report that he has developed a temperature over the last 24h. He was making a good postoperative recovery and had his urinary catheter removed 48h ago. He reports no chest symptoms. He is eating and drinking and has opened his bowels normally. He passed urine 2h ago. His past medical his- tory includes hypertension and . Up until 3 years ago he smoked 20 cigarettes a day. He does not drink alcohol. He is married and is a retired accountant. Examination, He has a temperature of 37.8°C with a pulse rate of 92/min and a blood pressure of 114/82mmHg. The oxygen saturations are 96 per cent on room air. He is comfortable in bed but looks flushed. He is orientated in time, place and person. His cardiorespiratory and abdominal examinations are unremarkable. The wound looks dry and the knee has a typical postoperative appearance.

a- How you will investigate the patient?	10marks
b- What is the likely diagnosis?	10 marks
c-How should he be managed?	10marks

2- Causes and types of lymphedema 20 marks3-What are the risk factors of deep vein thrombosis 25marks

4-Manifestations and management of median nerve injury 25 marks

Good Luck

امتحان الشفوى والاكلينيكي الثلاثاء 10/28 الساعة الثامنة صباحا ان شاء الله



Tanta University Faculty of Medicine General Surgery Department General Surgery Physical medicine 20th October 2014

All questions must be answered Number of Questions :3 Time Allowed : 3 hours Total marks : 100

1-Describe manifestations and management of thoracic outlet syndrome

2- Describe manifestations and management of acute lower limb ischemia

35 marks

35 marks

3- What are the zones of Flexor tendon injuries? 30 marks

5. C.S. 1

Good Luck

امتحان الشفوى والاكلينيكي الخميس10/28 الساعة الثامنة صباحا ان شاء الله

Lin M



Tanta University Faculty of Medicine General Surgery Department General Surgery ENT 22th October 2014

All questions must be answered Number of Questions :3 Time Allowed : 3 hours Total marks : 100

1-How could you assess a patient with polytrauma and Write the indication of endotracheal intubation in poly traumatized patient 35marks

2- Discuss briefly the Complications of thyroidectomy. 35marks

3- What is the differential diagnosis of midline neck swellings. 30marks

Good Luck

امتحان الشفوى والاكلينيكي الثلاثاء 10/28 الساعة الثامنة صباحا ان شاء الله



1- You are asked to review a 67-year-old woman on the ward who underwent a pelvic surgery 4 days ago. The nursing staff report that she has developed a temperature over the last 24h. He was making a good postoperative recovery and had her urinary catheter removed 48h ago. She reports tachypnea . She is eating and drinking and has opened his bowels normally. She passed urine 2h ago. Her past medical history includes hypertension and up until 3 years ago she smoked 20 cigarettes a day. She is married and is a retired accountant. Examination, She has a temperature of 37.8°C with a pulse rate of 92/min and a blood pressure of 114/82mmHg. The oxygen saturations are 96 per cent on room air. He is comfortable in bed but looks flushed. She is orientated in time, place and person. Her cardiac and abdominal examinations are unremarkable.

a- How you will investigate the patient?10marksb- What is the likely diagnosis?10 marksc-How should he be managed?10marks

- 2-DD of mass in suprapubic region in pregnant women. 20 marks
- 3-Complication of paraumbilical hernia in pregnant women. 25marks
- 4- DD of mass protruding from anus in pregnant female. 25marks

Good Luck

امتحان الشفوى والاكلينيكي الثلاثاء 10/28 الساعة الثامنة صباحا ان شاء الله



All questions must be answered Time Allowed : 3 hours Total marks : 100

1-Discuss the management of Diabetic foot.

35marks

2- Clinical presentation and management of infantile intestinal obstruction. 35marks

3- A 60-year-old retired plumber is referred to the endoscopy unit by his general practitioner (GP). He has been suffering from heartburn for 5 years and is now complaining of difficulty in swallowing. He says he has to chew his food more than he used to and finds it difficult to eat meats. Sometimes he suffers shocking at when sleeping. Despite this, he denies any weight loss and feels well in himself. He has been a heavy smoker for about 40 years. He has not been to his GP before, as he thought the heartburn was probably related to his smoking. He is now concerned about his difficulty in swallowing.

By examination There are no abnormal physical signs on full examination. An oesophagogastroduodenoscopy (OGD) is performed and a picture is taken.

1- What are the histological changes to the lower oesophagus? •

2- What are the possible causes of this patient's dysphagia? •

3- What is your recommended treatment?

30marks

Good Luck

سوف تعقد امتحانات الشفوى والاكلينيكي بالقسم يوم 26اكتوبر باذن الله الساعة الثامنة صباحا للماجستير

ويوم الاحد 27 للدبلوم